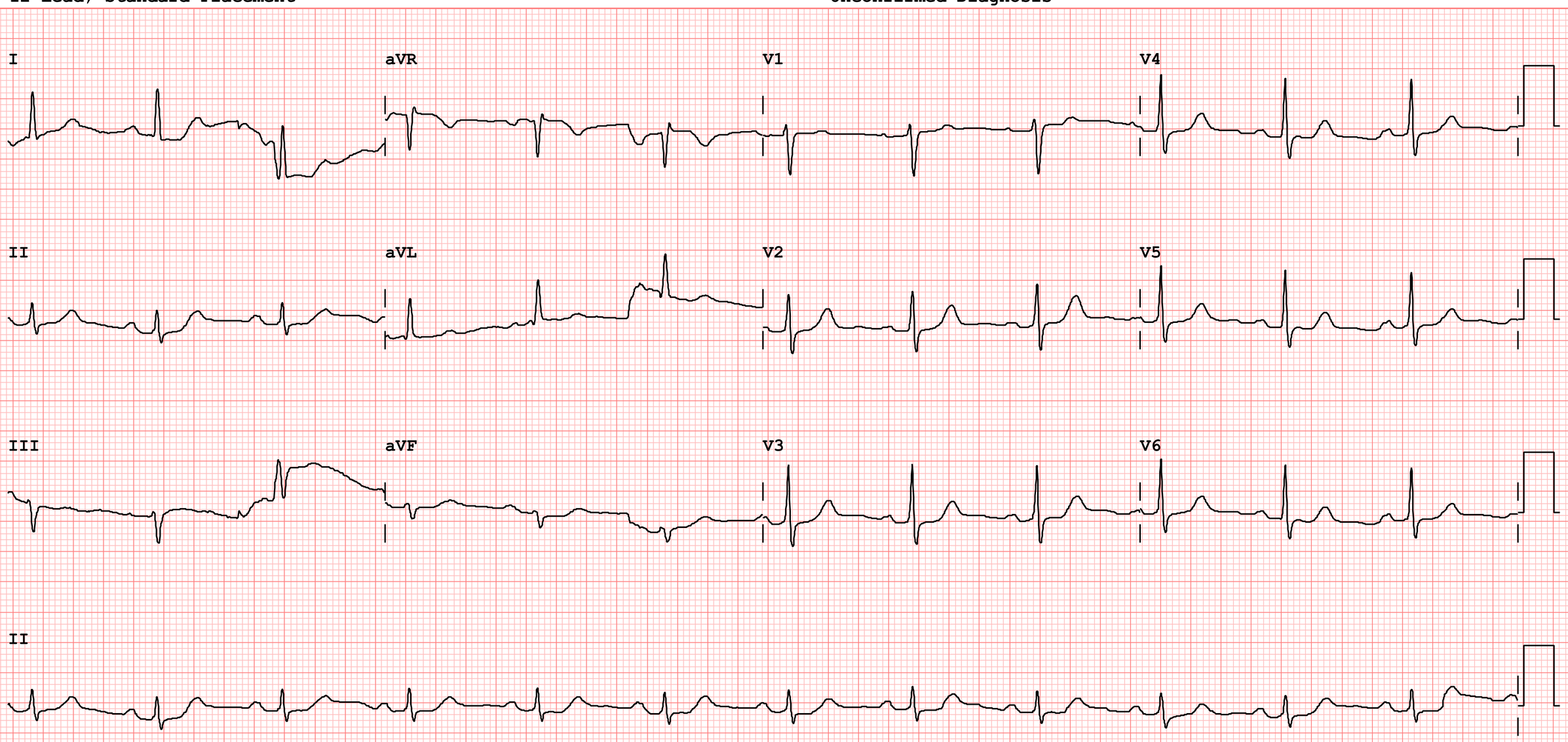
CHINTHAKINDI LAXMINARAYANA 11/04/2022 10:56:22

76 Years Male SRINIVASA HEART CENTRE,HNK,WGL.

Rate	72	. SINUS RHYTHM	normal P axis, V-rate 50- 99
RR	833	. BORDERLINE LEFT AXIS DEVIATION	QRS axis (-15,-29)
PR	188	. ABNORMAL R-WAVE PROGRESSION, EARLY TRANSITION	QRS area>0 in V2
QRSD	103	. MINIMAL ST DEPRESSION, LATERAL LEADS	ST <-0.04mV, I aVL V5 V6
QT	379	. BASELINE WANDER IN LEAD(S) I,aVL	
QTcB	415		
QTcF	403		
--AXIS--			
P	20		
QRS	-17		
T	56		

- BORDERLINE ECG -

12 Lead; Standard Placement Unconfirmed Diagnosis



Device: Speed: 25 mm/sec Limb: 10 mm/mV Chest: 10.0 mm/mV F 60~ 0.15-150 Hz 100B CL? P?